



Diagnostic Images

Diagnostic Images: MRI Spine

Meenakshi Paramasivan *

HOD - Department of Radiology, Kauvery hospital, Tirunelveli, Tamil Nadu

*Correspondence

Clinical Images

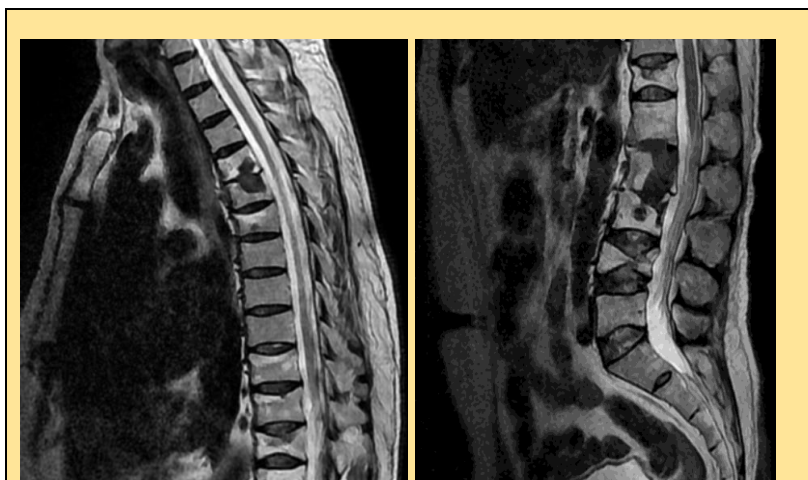

Fig (1): Osteolytic soft tissue intensity contiguous lesion & Osteolytic soft tissue intensity contiguous lesion D4-D5 intervertebral disc & vertebral bodies L1-L2, L2-L3 intervertebral discs & vertebral bodies.

Citation: Meenakshi Paramasivan. Diagnostic Images: CT Brain Spotters. Kauverian Med J. 2026;3(8):79-80.

Academic Editor: Dr. Venkita S. Suresh

ISSN: 2584-1572 (Online)



Copyright: © 2026 by the authors. Submitted for possible open access publication under the terms and conditions.

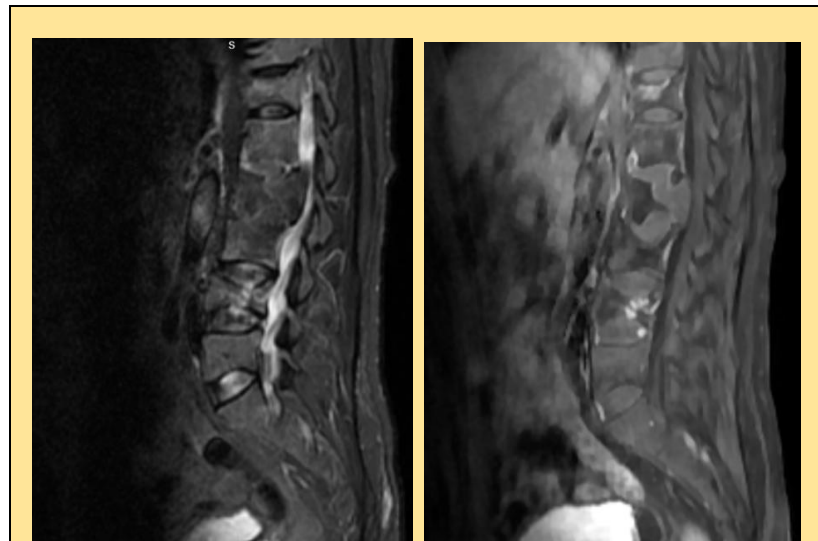

Fig (2): Intraspinal soft tissue component at L2 level & Peripherally enhancing intraspinal soft tissue component at L2 level compressing on thecal sac

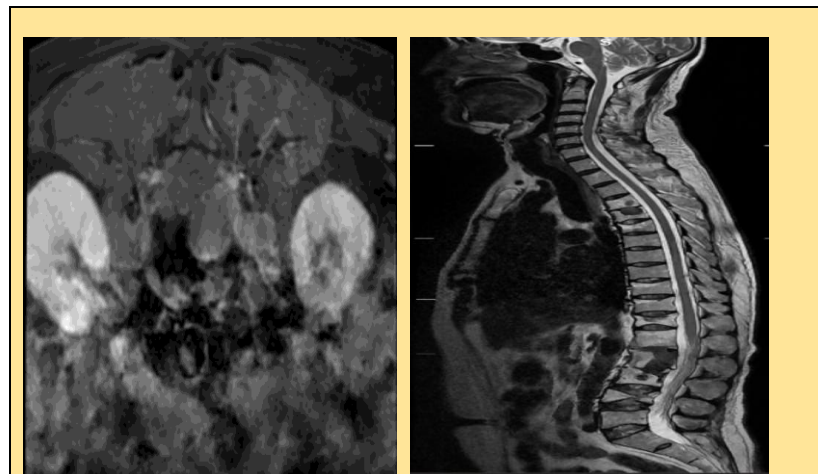

Fig (3): Intraspinal, bilateral paravertebral and psoas abscesses at L3 - L4 level & Infective etiology of multiple dorsolumbar vertebrae with multiple vertebral collapse

Diagnosis : Features of Spinal Tuberculosis - Pott's Spine.